

P. LACOMBE

Femme de 36 ans

**Hémoptysies chez une patiente présentant une
aménorrhée de 27 semaines**

Artère pulmonaire estimée à 37 mm













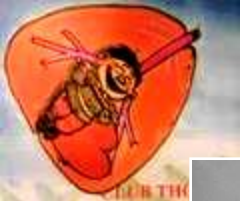

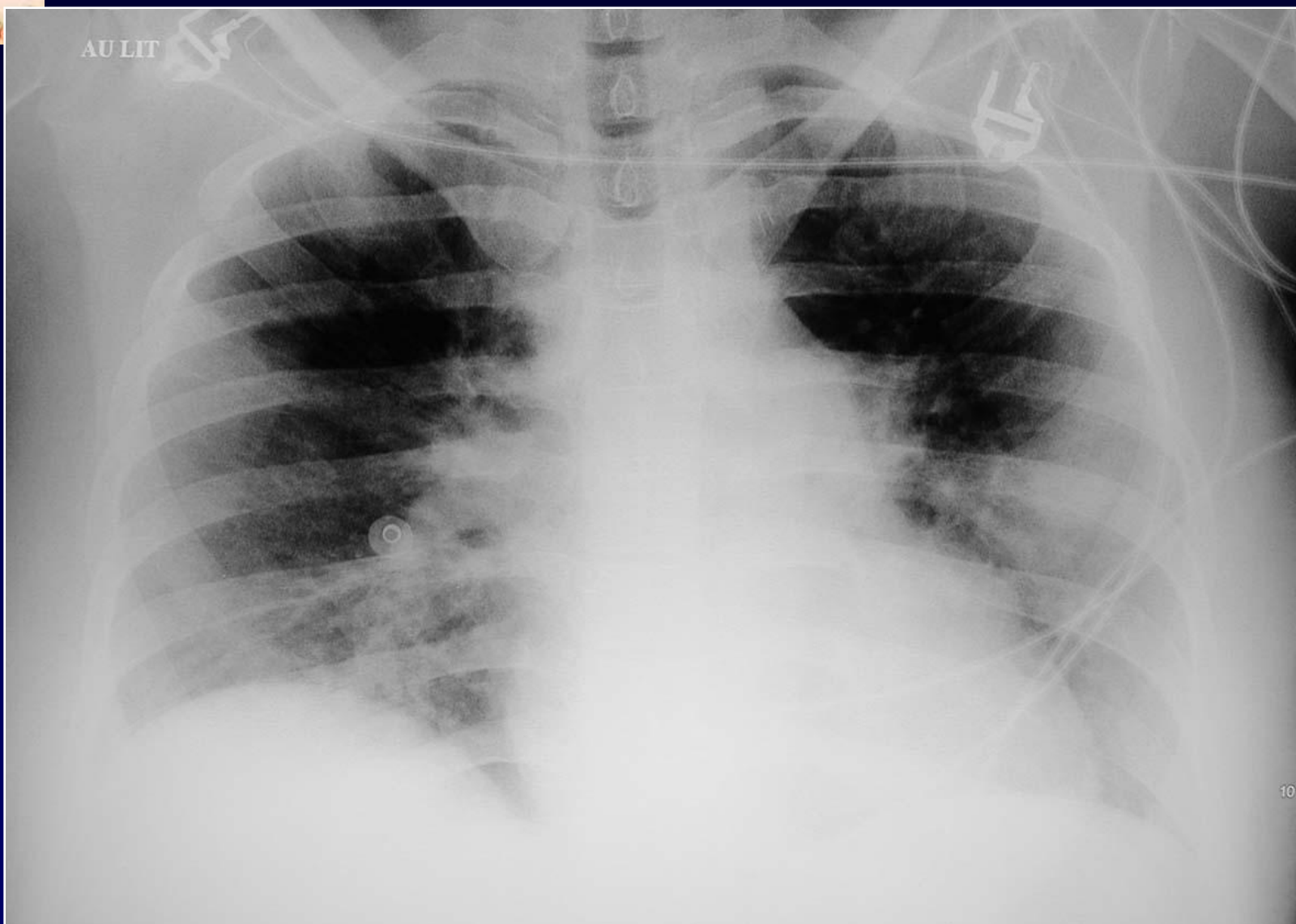

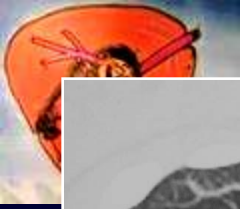

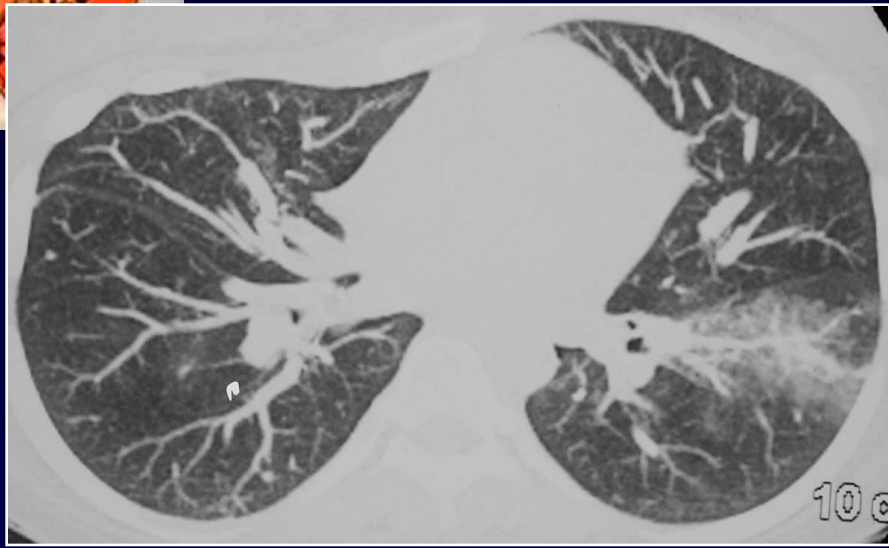

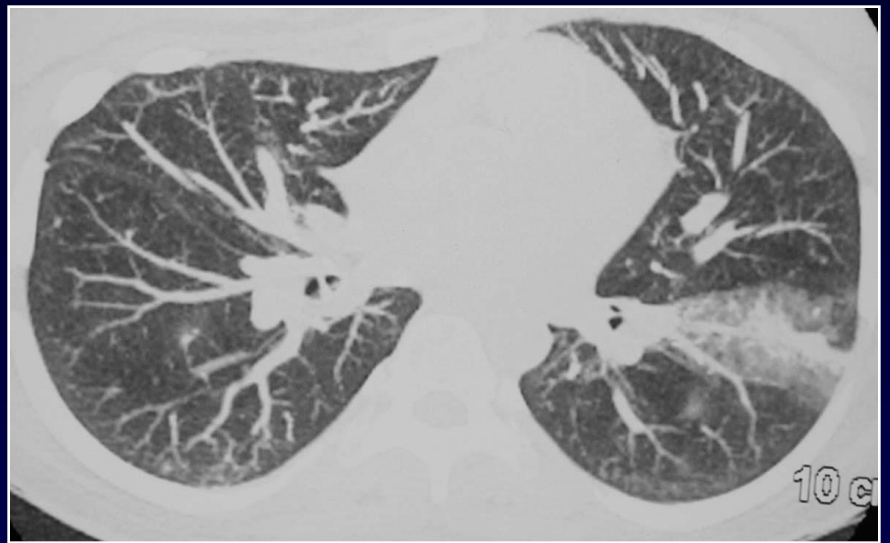

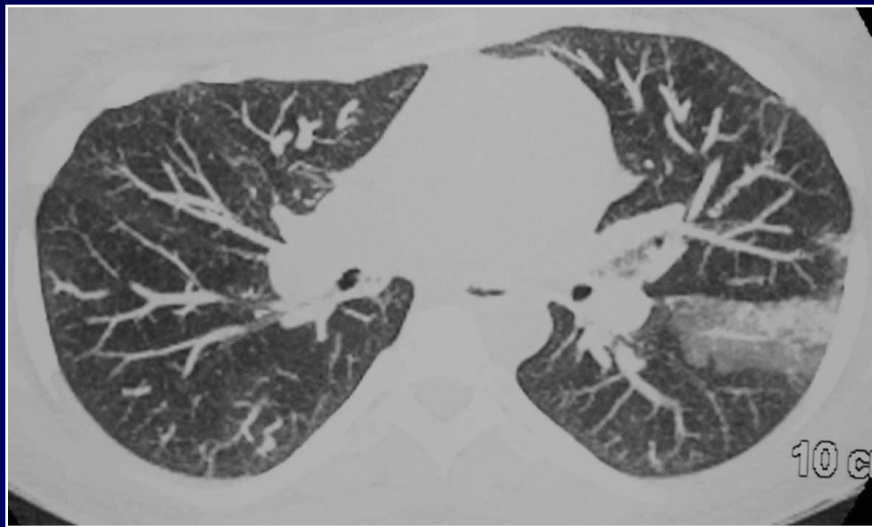

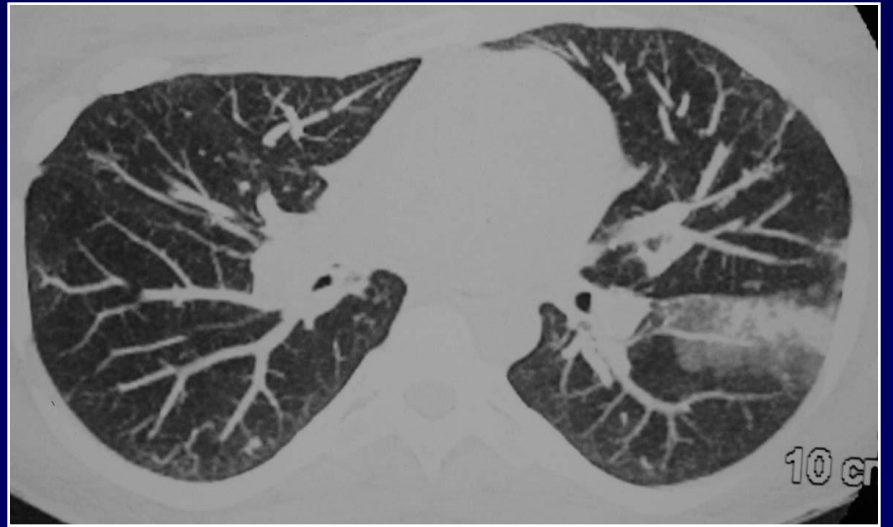

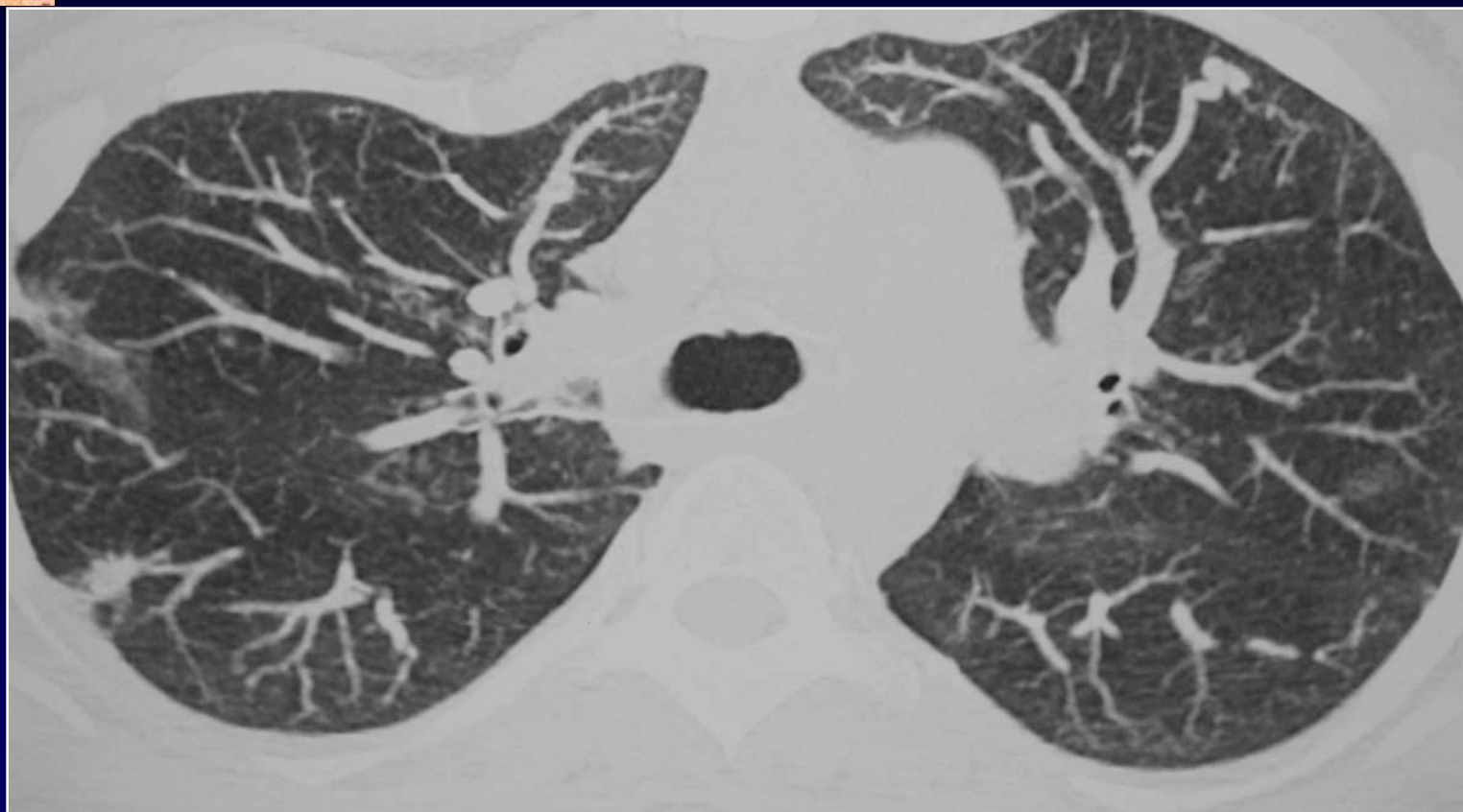

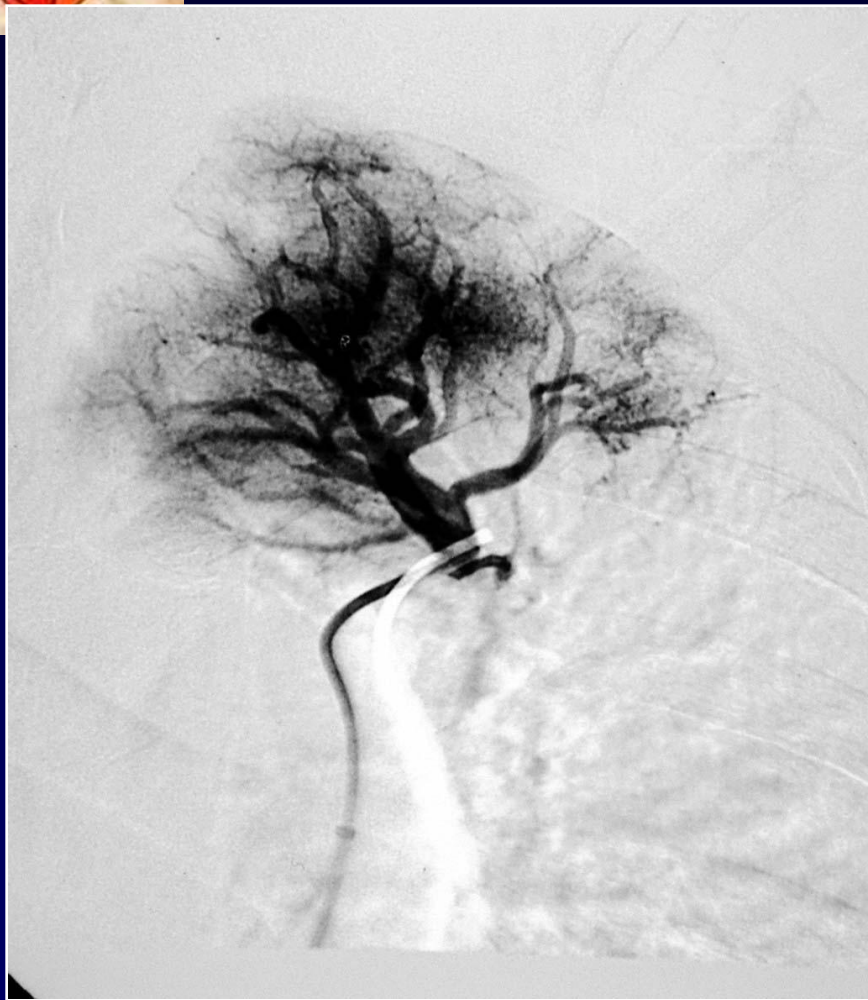

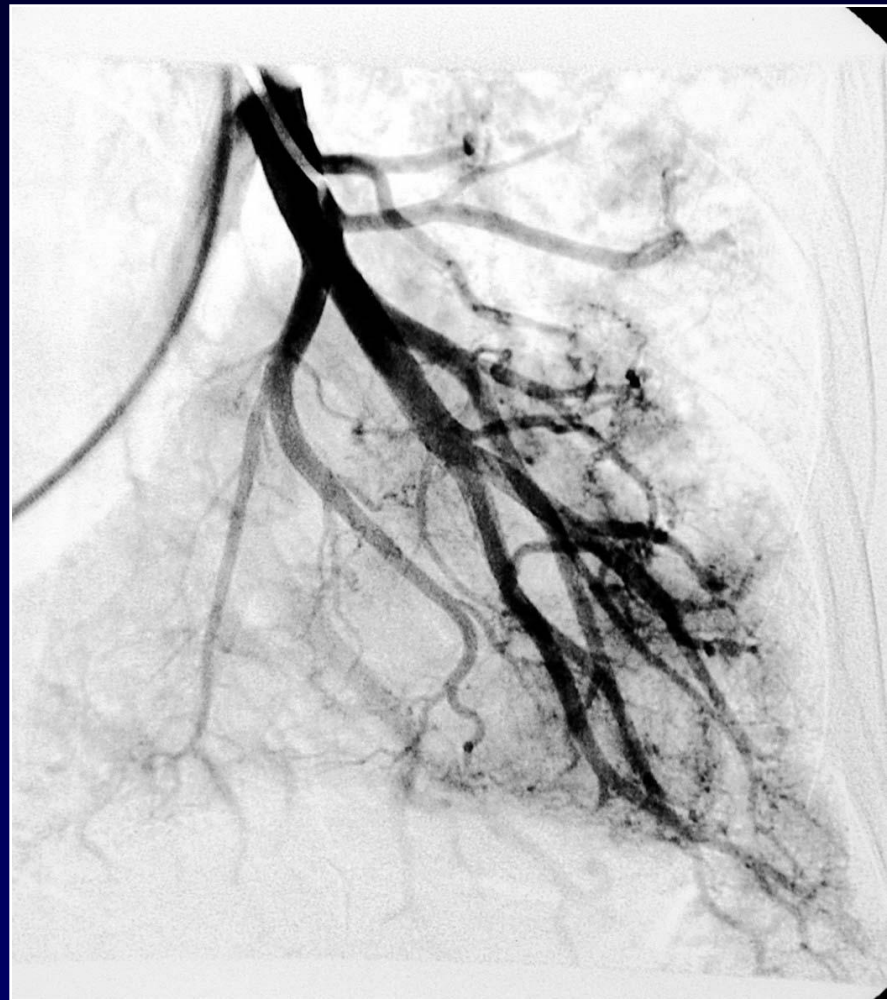

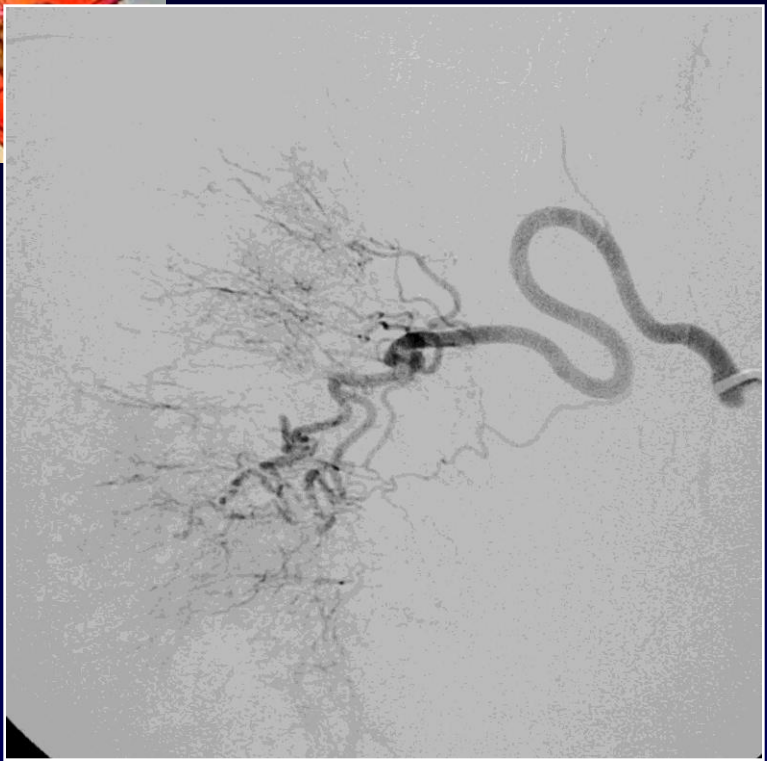

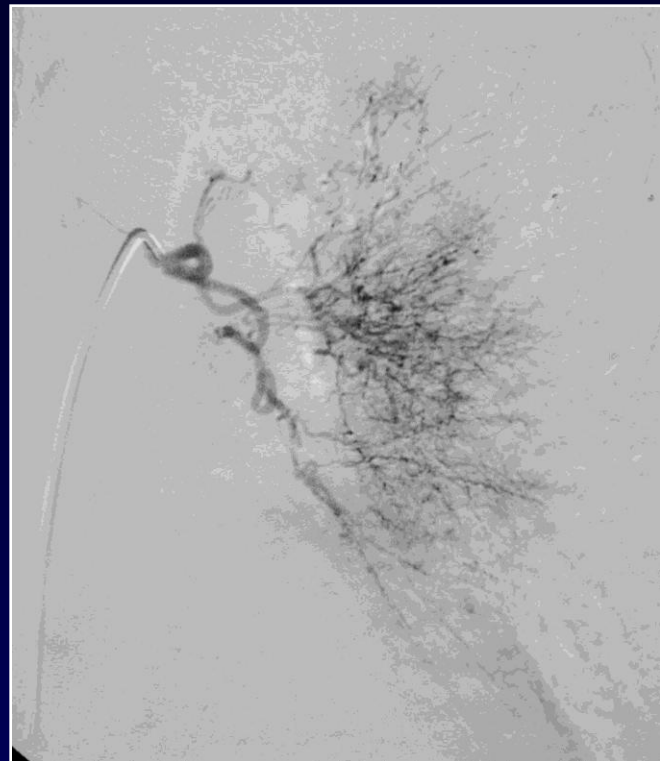

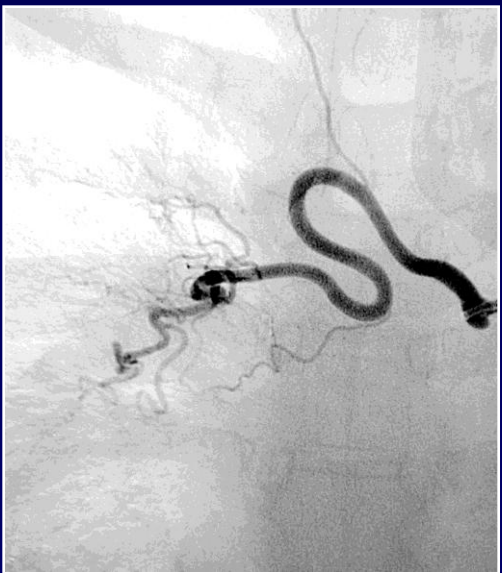

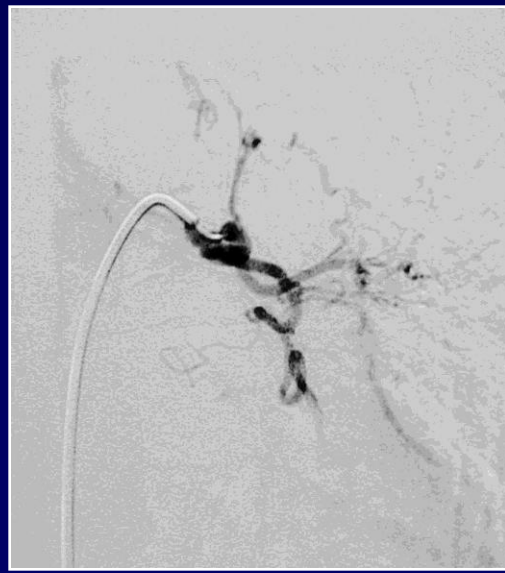

Diagnostic ?



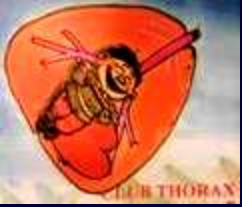

Cœur pulmonaire chronique post-embolique avec hypervascularisation systémique bronchique bilatérale

Embolisation bronchique